

Review Article

Anomalous venous blood flow and iron deposition in multiple sclerosis

Ajay Vikram Singh¹ and Paolo Zamboni²

¹*Department of Physics, European School of Molecular Medicine (SEMM), IFOM-IEO Campus, Centro Interdisciplinare Materiali e Interfacce Nanostrutturati (CIMAINA), University of Milan, Milan, Italy;*

²*Vascular Diseases Center, University of Ferrara, Ferrara, Italy*

Multiple sclerosis (MS) is primarily an autoimmune disorder of unknown origin. This review focuses iron overload and oxidative stress as surrounding cause that leads to immunomodulation in chronic MS. Iron overload has been demonstrated in MS lesions, as a feature common with other neurodegenerative disorders. However, the recent description of chronic cerebrospinal venous insufficiency (CCSVI) associated to MS, with significant anomalies in cerebral venous outflow hemodynamics, permit to propose a parallel with chronic venous disorders (CVDs) in the mechanism of iron deposition. Abnormal cerebral venous reflux is peculiar to MS, and was not found in a miscellaneous of patients affected by other neurodegenerative disorders characterized by iron stores, such as Parkinson's, Alzheimer's, amyotrophic lateral sclerosis. Several recently published studies support the hypothesis that MS progresses along the venous vasculature. The peculiarity of CCSVI-related cerebral venous blood flow disturbances, together with the histology of the perivenous spaces and recent findings from advanced magnetic resonance imaging techniques, support the hypothesis that iron deposits in MS are a consequence of altered cerebral venous return and chronic insufficient venous drainage.

Journal of Cerebral Blood Flow & Metabolism advance online publication, 2 September 2009; doi:10.1038/jcbfm.2009.180

Keywords: cerebral venous hemodynamics; cerebrospinal venous insufficiency; demyelination; iron overload; multiple sclerosis; oxidative stress

Cerebral veins and iron stores in multiple sclerosis

Multiple sclerosis (MS) is an inflammatory, demyelinating disease of the central nervous system (CNS) of elusive origin, which is widely considered to have autoimmune determinants. The multistep mechanism of the disease involves inflammation, demyelination, and neurodegeneration (Compston and Coles, 2002; Barnett and Sutton, 2006; Frohman *et al*, 2006). Interestingly, from the time of the first histologic description of Charcot, MS plaques is known to be venocentric (Charcot, 1868; Barnett and Sutton, 2006). Both magnetic resonance imaging (MRI) venography and postmortem studies show a central vein oriented on the long axis of the inflammatory lesion (Kermode *et al*, 1990; Kidd *et al*, 1999; Tan *et al*, 2000; Fog, 1964, 1965). In addition, common to several neurodegenerative

disorders, the brain and spinal cord of MS-affected patients contain abnormally high levels of redox-active metals, particularly iron (Sayre *et al*, 2005), documented by advanced MRI (Haacke *et al*, 2005; Tjoa *et al*, 2005) and enhanced histochemical methods (Sayre *et al*, 2005; LeVine and Chakrabarty, 2004). Histologic studies show the peculiar disposition of the iron stores in MS constantly encircling the venous wall, as shown in Figure 1 (Adams, 1988, 1989; Adams *et al*, 1989). Iron stores are arranged in hemosiderin deposits as well as in ferritin-like structures inside the macrophage, curiously resembling perivenous iron stores commonly observed in peripheral venous disease. Starting from histology, it has been delineated an impressive parallel between the inflammatory process activated in the course of chronic venous disorders (CVDs) (Zamboni, 2006; Zamboni *et al*, 2008), and that profoundly studied in MS (Minagar *et al*, 2006; Frohman *et al*, 2006), although a parallel evidence of venous hemodynamic (VH) impairment in MS was still lacking (Zamboni, 2006). However, two important occurrences have taken place in the past 2 years: (1) a demonstration of altered venous flow in the cerebral venous system in the course of MS and (2) the

Correspondence: Professor P Zamboni, Director Vascular Diseases Center, University of Ferrara, Milan, Italy.
E-mail: zmp@unife.it

Received 27 April 2009; revised 27 July 2009; accepted 29 July 2009

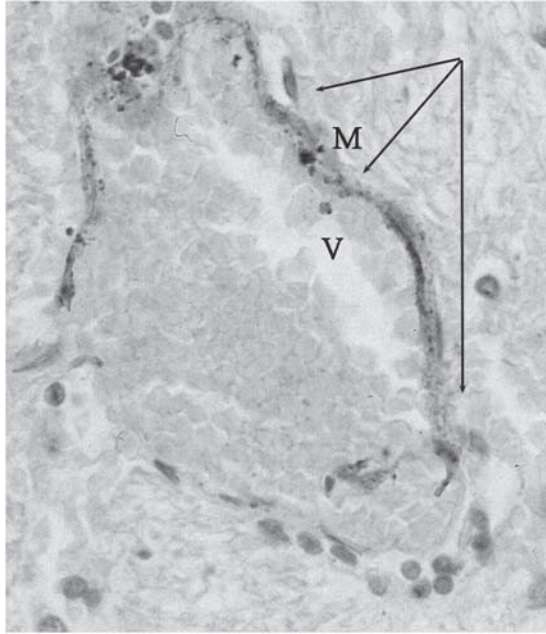

Figure 1 Histology of a brain MS plaque (hematoxylin-eosin $\times 50$). The figure depicts a streak of blood (arrows) encircling the wall of a vein (V) at the center of an MS brain plaque. Heme iron triggers macrophages infiltration, demonstrated by the presence of iron-laden phagocyte (M).

development of advanced MRI techniques that have brought about an extraordinary improvement in the capacity to assess iron stores and cerebral veins.

This review delineates the role of iron in the complex pathogenesis of MS and corroborates the hypothesis that iron overload in MS is secondary to disturbed venous flow in the cerebral veins.

Metallobiology of central nervous system iron and putative role in pathogenesis of multiple sclerosis

Physiologic Role and Regulation of Iron in the Central Nervous System

Iron is important for CNS physiology as it acts as cofactor for enzyme cascade of neural metabolism and ATP production. Further, it is required by all living cells, whether neuronal or other cells, taking part in tissue formation, angiogenesis, oxygen transport, electron transfer, and neurotransmitter synthesis (Chua *et al*, 2007). Most importantly, iron is instrumental in myelination and oligodendrocyte development as it is required by most of the growth factors involved in these processes. This fact is supported by such evidence as low iron content in hypomyelinated brains and deeply stained iron-enriched oligodendrocytes in the white matter of normal and diseased brains (Todrigh *et al*, 2009). Moreover, neuronal cells from the brain and spinal

cord use iron for routine functions and maintenance of cellular homeostasis that can be reflected by the presence of abundant transferrin receptors on brain capillary endothelial cells (Sipe *et al*, 2002; Ke and Qian, 2003).

Transferrin is a glycoprotein that is responsible for iron homeostasis *in vivo*; it maintains the iron pool in the systemic circulation by binding with iron tightly but reversibly. Oxygen is the elixir of life, and glial cells in the brain require more oxygen and glucose consumption to generate a continuous ATP pool *in vivo* than do other organs. A continuous ATP pool is essential to normal functioning of the brain, which is one of busiest organs and keeps all other organs active and under control. Neurons are highly polarized, and proteins of neuronal homeostasis and CNS physiology are synthesized in cell bodies and then transported to functional sites at synapses. In cooperation with iron regulatory proteins, ferritin, and ferroportin, transferrin maintains the iron requirement under control across neuron transport in the CNS by regulating iron absorption, transport, storage, and utilization by brain cells (Rouault, 2001; Yang *et al*, 1984; Chua *et al*, 2007).

Role of Iron in Aging

With advancing age, iron accumulates in the brain and has been associated with senile dementia, many cognitive dysfunctions, and neurodegenerative disorders (Altamura and Muckenthaler, 2009). Although it is unclear how iron accumulates as age progresses, in a recent report Jeong and coworkers showed that multiple mechanisms may lead to iron accumulation in neurons and glia. These mechanisms include dysregulation of the proteins involved in iron influx and sensing of intracellular iron; iron accumulation in ventral motor neurons secondary to blockage of anterograde axonal transport; and increased mitochondrial iron load (Jeong *et al*, 2009). This finding may pave the way to a better understanding of iron accumulation in the aged brain.

Moreover, anatomic and metabolic features of the aged brain make it more susceptible to iron accumulation and subsequent reactive oxygen species-mediated toxicity. Glia, the principal cells in the brain that provide metabolic and anatomic support to neurons and other CNS cells, have a high lipid content and a greater requirement for glucose and oxygen for the ATP pool in the brain (Giaume *et al*, 2007). A higher lipid and oxygen content, in the presence of iron in glial cells and associated neurons, creates an environment of peroxidation of lipids, proteins and DNA in the aged brain through the Fenton reaction, described in later section (Zaleska and Floyd, 1985; Van Rensburg *et al*, 2004). In addition, low antioxidant activity and low regenerative capacity of brain cells after injury, render the aged brain weak in combating iron-mediated toxicity in older people (Van Rensburg *et al*, 2004).

Role of Iron in Neurodegenerative Disorders

The role of metallobiology in neurodegenerative disorders has long been implicated, with particular attention given to iron as it is one of the most important redox metals, which have been largely linked to senile toxicity and neurodegenerative disorders such as Alzheimer's and Parkinson's diseases and aging patients (Bush, 2000; Sullivan, 2004; Altamura and Muckenthaler, 2009; Stankiewicz *et al*, 2007; Stankiewicz and Brass, 2009). The redox switching capability of iron from ferrous to ferric state, and *vice versa*, makes it one of the most dangerous catalytic elements responsible for the neurodegenerative process (Levenson and Tassabehji, 2004). The role of iron in the neurodegenerative process can be best described in three distinct phases: accumulation, invasion, and catalytic activity. Iron accumulation in the brain follows a nonuniform distribution, both regionally and cellularly, that reflects the differential requirements of iron and its regulation in proportion to regional brain activity. Regions of the brain that are associated with motor functions (extrapyramidal regions) tend to have more iron than nonmotor-related regions (Koeppen, 1995). Similarly, oligodendrocytes, microglia, and neurons undergo deep immunostaining in the aged brains of patients with Alzheimer's and Parkinson's diseases, indicating a higher than usual cellular iron content (Levenson and Tassabehji, 2004; Zecca *et al*, 2004). Particularly in microglia, a higher iron content clearly depicts the role of iron in activating the immunoinflammatory cascade in neurodegenerative disorders (Zecca *et al*, 2004). During invasion and increased activity, stored iron generates free radicals and reactive oxygen species in the aged brain, as evidenced by higher heme oxygenase-I, which contributes to increased susceptibility to oxidative stress in older people (Hirose *et al*, 2003). Biochemical events surrounding iron-mediated catalytic events, which give rise to oxidative stress and free radical generation can be given as



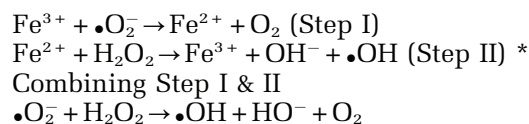

*Known as Fenton reaction (Hunt, 2009).

Iron Overload in Multiple Sclerosis

Although investigations into the role of iron in MS are still few, many high-resolution MR techniques have shown stored iron regions inside the brain and spinal cord. Moreover, in experimental autoimmune encephalomyelitis (EAE), an animal model of MS, dietary modifications have revealed an incidence of EAE in ~70% of mice with a normal iron level or iron overload, but 0% in iron-deficient mice. This is clear evidence that iron deficiency protects against the progress of MS in mice with induced EAE, with

obvious clinical implications (Grant *et al*, 2003). The authors speculated that the failure of iron-deficient mice to develop EAE is impressive, but controversy remains as iron deficiency may lead to much more serious health hazards. However, they conclude that any of the pharmaceutical approaches to inhibiting EAE are less effective than iron deficiency. Another study that correlated iron overload and MS revealed variations in the level of protein expression involved in iron homeostasis. Sfagos *et al* investigated the serum concentration of soluble transferrin receptor in a group of MS patients. The levels were found to be significantly higher in patients with active MS, in both progressive and relapsing-remitting clinical forms, than in controls. Serum ferritin levels were also significantly elevated in patients affected by the active and progressive form of MS. These findings reinforce the above argument, which proposes local iron overload as a pivotal signal of the inflammatory chain in MS (Sfagos *et al*, 2005). In addition, higher levels of soluble transferrin receptors and increased transferrin receptor in the serum of nonanemic MS patients with active disease, which reflect increased iron turnover, may indicate active inflammation with ongoing oxidative damage that is not detectable by patient history or examination (Abo-Krysha and Rashed, 2008). In a recent review, Trapp and Stys hypothesized in MS that imbalance in the increased energy demand of impulse conduction along excitable demyelinated axons, together with reduced axonal ATP production, induce a hypoxia-like state in chronically demyelinated axons, caused by mitochondria and ion-gated channel dysfunction (Trapp and Stys, 2009).

Biological Links of Iron Overload to Autoimmune Inflammation in Multiple Sclerosis

Multiple sclerosis is believed to be primarily an autoimmune disorder with an initial trigger suspected among environmental factors (including viral infection, bacterial lipopolysaccharides, and superantigens) impacting a genetic predisposition. The initial trigger facilitates the movement of autoreactive T-helper (Th) cells and demyelinating antibodies from the systemic circulation into the CNS through disruption of the blood-brain barrier (Noseworthy *et al*, 2000).

Autoimmune cells mainly destroy oligodendrocytes, the cells responsible for creating and maintaining a fatty layer known as the myelin sheath, which helps the neurons to carry action potentials across axonal pole. In MS, this myelin sheath becomes thin or completely disappears. Most importantly, due to the repeated attacks of autoimmune cells, the remyelination capacity of the insulating sheath is lost, leading to scar-like plaques or lesions situated around the damaged axons (Chari, 2007). However, in such a scenario, iron overload and oxidative stress may be the underlying cause that

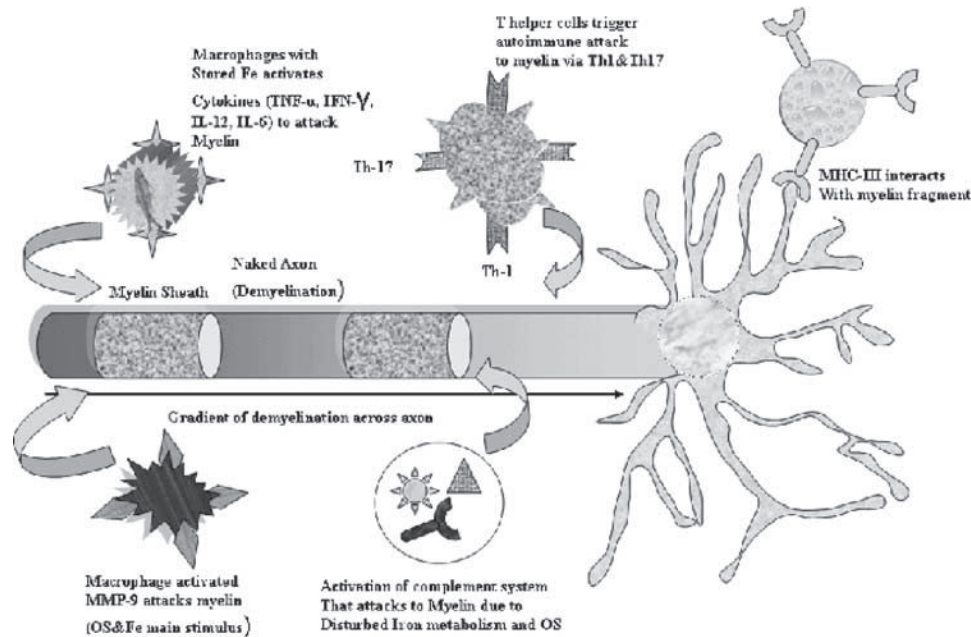

Figure 2 Autoimmunity attack to myelin. The role of major cells from immune cascade those attack and damage to the myelin sheath under autoimmune modulation across cerebrospinal region, triggered by iron overload and oxidative stress (IL, interleukin; Th, T-helper cells; MMP, matrix metallo proteinase; MHC, major histocompatibility complex; TNF- α , tumor necrosis factor- α ; IFN- γ , interferon- γ).

leads to immunomodulation in chronic MS. Perivascular extravasation of erythrocytes has been demonstrated in plaques of patients with a recent relapse of MS (Adams, 1988). Biologically, the erythrocyte is degraded in the tissues by heme oxygenase. This enzyme, together with carbon monoxide, which is one of the products of the reaction, is a major regulator of the T-lymphocytes CD4+ (Brusko *et al*, 2005). In addition, the iron deposits represent a powerful chemotactic stimulus that attracts macrophages. This is confirmed by the presence of iron-laden macrophages in the MS plaques, as shown in Figure 1 (Adams, 1988, 1989; Zamboni, 2006; Zamboni *et al*, 2008).

Furthermore, it has been observed that the cells involved in iron overload having the greatest effect on immunity are the macrophages, and that there is a close relationship between iron and the major cells of adaptive immunity, the T-lymphocytes, as they have a major function in recycling the iron from hemoglobin (Porto *et al*, 2007).

Figure 2 describes the role of major cells from immune cascade those attack and damage to the myelin sheath across cerebrospinal region triggered by iron overload and oxidative stress during the course of autoimmune inflammation.

Moreover, INF- γ is produced by T-lymphocytes and seems to be the main mediator of neurodegeneration (Brusko *et al*, 2005; Frohman *et al*, 2006).

However, INF- γ is simultaneously responsible for T-lymphocyte apoptosis. Therefore, under normal conditions, a positive feedback loop resulting in a high local concentration of INF- γ cannot develop.

Several studies have shown the role of iron in T-lymphocyte regulation, and iron induces their refractoriness to INF- γ /STAT1 signaling. Thus, iron can determine a longer survival of T-lymphocytes exposed to INF- γ , increasing the potentiality of INF- γ -mediated neuronal damage (Regis *et al*, 2005).

Physiology of cerebral venous return and venous blood flow alterations discovered in multiple sclerosis

The blood leaves the brain by using the back propulsion of the residual arterial pressure (*vis a tergo*), complemented by antegrade postural and respiratory mechanisms (*vis a fronte*) as shown in Figure 3 (Ursino and Lodi, 1997; Schaller, 2004; Menegatti and Zamboni, 2008).

The latter consists of increased venous outflow during inspiration, thanks to increased thoracic negative pressure, which improves the aspiration of blood toward the right atrium. Moreover, the supine posture favors cerebral venous outflow through the internal jugular veins (IJVs); on the contrary, in the upright position, blood is redirected through the vertebral veins and the azygous vein (AZ), which become the predominant pathways in that position (Ursino and Lodi, 1997; Schaller, 2004; Menegatti and Zamboni, 2008).

It has been recently shown that MS is significantly associated with a condition defined as chronic cerebrospinal venous insufficiency (CCSVI)

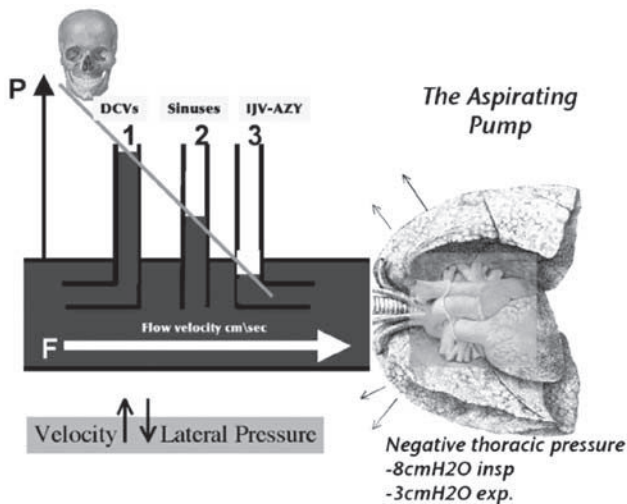

Figure 3 Physiology of cerebral venous return. The blood leaves the brain by using the back propulsion of the residual arterial pressure (*vis a tergo*), much more important in the cerebral veins, complemented by antegrade postural and respiratory mechanisms (*vis a fronte*), which has a major function in the dural sinuses and in the jugular and azygous vein (IJV-AZ). In fact, the blood flow velocity is higher close to the chest, due to the negative thoracic pressure gradient, increased by inspiration. According to the Bernoulli law, by increasing the blood flow velocity there is a corresponding reduction of the lateral pressure resulting in a natural aspiration of the deep cerebral veins (DCVs) into the sinuses, and finally into the main outflow extracranial pathways, IJV-AZ.

(Zamboni *et al*, 2009a, b, c). The CCSVI is characterized by multiple stenoses of the principal pathways of extracranial venous drainage, the IJVs and the AZ, with opening of collaterals, clearly demonstrated by means of selective venography, as depicted in Figure 4. The presence of stenotic lesions that cannot be crossed by postural and respiratory mechanisms explains the higher rate of reverse flow recorded in the main extracranial venous outflow route.

In MS patients, venous stenoses in the main cerebrospinal outflow pathways were never found to be isolated. Rather, they were combined in the IJVs, AZ, and lumbar systems, defining four main patterns of distribution (Zamboni *et al*, 2009b):

- (i) Type A pattern (30%) is characterized by a stenobstruction of the proximal AZ, associated with a closed stenosis of one of the two IJVs, with a compensatory contralateral IJV that appears with an ample cross-sectional area;
- (ii) Type B pattern (38%) is characterized by significant stenoses of both IJVs and the proximal AZ;
- (iii) Type C pattern (14%) is characterized by bilateral stenosis in both IJVs, with a normal AZ system;
- (iv) Type D pattern (18%) is characterized by the multilevel involvement of the AZ and lumbar systems. Association with the IJVs was observed in approximately 50% of cases,

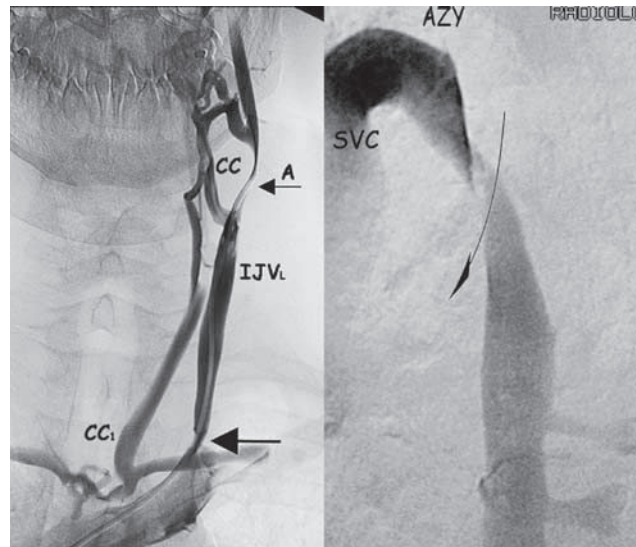

Figure 4 Extracranial venous stenosis associated to MS (CCSVI). Selective venography in the course of CCSVI associated to MS. Left: proximal stenosis of the left IJV (arrow) with agenesis more distally (A). Intra-extra cranial collateral circle (CC1) represented by condylar veins shunts the double block, whereas the agenesis is bypassed by an extracranial collateral (CC). Right: Twisting of the descending segment of the AZ just below the arch communicating with the superior vena cava (SVC).

causing an additional obstruction in these patients. Type D is significantly associated with the PP course of MS, characterized by a plaque topography in the spinal cord.

The CCSVI brings about an overturning of the above-described postural and respiratory mechanisms, rendering abnormal the physiology of cerebral venous return (Zamboni *et al*, 2007, 2009b, c). Combined transcranial and extracranial echo-color-Doppler allows for measurement of VH parameters indicative of CCSVI (Zamboni *et al*, 2009c). The CCSVI diagnosis needs to fulfill at least 2 out of 5 VH parameters (Zamboni *et al*, 2009b, c). The detection of ≥ 2 parameters in the same subject was never observed in controls (Zamboni *et al*, 2009c), but perfectly overlapped with the diagnosis of clinically definite MS (sensitivity 100%, specificity 100%, positive predictive value 100%, and negative predictive value 100%). Despite the strong association found between CCSVI and MS, it has not yet been clarified whether such extracranial venous obstructions can be considered a cause or an effect of MS.

Role of Venous Collateral Circulation and the Concept of Vicarious Venous Shunt

Significant obstacles to the main venous outflow collectors, with overload of collaterals and associated refluxes, have been described at the level of the iliac veins in obstructive CVD, and also in the inferior vena cava in primary Budd-Chiari syndrome (Bergan *et al*, 2006; Raju *et al*, 2006; Lee *et al*, 2006).

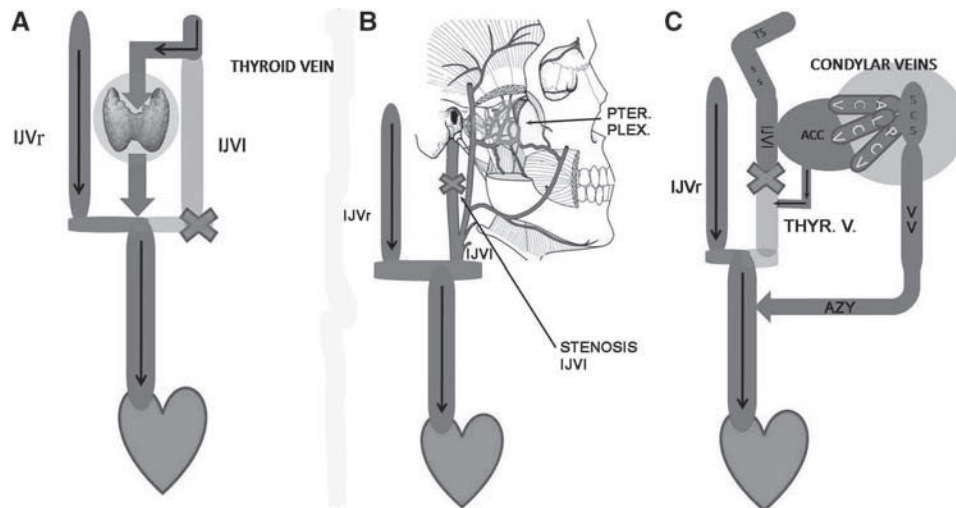

Figure 5 Main collateral circles activated in the course of CCSVI-MS. Substitute circles frequently activated in the course of chronic obstruction of the IJVs. (A) The superior and the middle thyroid veins drain into the IJVs, whereas the inferior thyroid vein drains into the brachiocephalic trunk, permitting to bypass the obstacle. (B) The pterygoid plexus (PTER. PLEX.) is one of the preferential intra-extracranial venous anastomoses. (C) The three condylar veins, connected, respectively, with the thyroid veins and with the vertebral plexus.

Similarly, in CCSVI, the main extracranial cerebrospinal veins are blocked, with opening of substitute circles. When venous flow is deviated into collaterals to bypass an obstacle, there exists an anatomic bypass called a vicarious shunt (Franceschi, 2009; Zamboni *et al*, 2009a).

This type of shunt is desirable because it bypasses blocked veins and thereby reduces resistance to drainage. Blood flows regularly in the substitute circle under the effects of distal cardiac residual pressure and proximal thoracoabdominal aspiration. Opening of extracranial draining anastomosis is depicted by vascular imaging in CCSVI (Zamboni *et al*, 2009b) as shown in Figure 4. However, the time of venous outflow is longer than normal, leading to insufficient venous drainage, as confirmed by the mean transit time measured in MR perfusion study, even in normal-appearing white matter (Law *et al*, 2004). The main collateral pathways activated in the course of CCSVI are depicted in Figure 5: the condylar venous system, the pterygoid plexus, the thyroid veins. Additionally, the suboccipital cavernous sinus and the hemiazygous-lumbar venous anastomosis with the left renal vein may also become prominent substitute circles. Collateral circulation prevents brain edema and intracranial hypertension (Schaller, 2004; Zamboni *et al*, 2009a), and ensures a correct but slower, and thus insufficient, venous drainage.

Peculiarity of Anomalous Cerebral Venous Blood Flow in Multiple Sclerosis and Possible Contribution to the Inflammatory Chain

Blocked extracranial venous blood outflow causes a high rate of cerebral venous reflux in MS patients, as

shown in earlier studies (Zamboni *et al*, 2007, 2009a,b,c). This detected reflux, propagated from the chest and neck veins into the parenchymal veins of the brain, may have an important function in explaining the mechanism of iron overload in MS. By contrast, venous reflux and oscillatory flow in the periventricular veins have not been found in patients affected by other neurodegenerative diseases with increased iron stores, such as Alzheimer's and Parkinson's diseases, and amyotrophic lateral sclerosis, as shown in Table 1. The VH parameters detected in these and other miscellaneous neurologic disorders closely resembled those found in healthy controls and healthy elderly subjects (Zamboni *et al*, 2009b,c). More specifically, the rate of venous reflux flow detected in the main extracranial cervical veins of MS patients was 70% with respect to 0% detected in the three control populations. It has been shown that extracranial reflux was also transmitted up to the deep cerebral venous system in 50% of MS cases, as shown in Figure 6, but was detected neither in healthy controls nor in patients with other neurologic diseases (Table 1) (Zamboni *et al*, 2009b,c).

Altered hemodynamics have been documented by transcranial echo-color-Doppler in veins anatomically related to MS lesions. These alterations cause a high rate of reverse flow with a chaotic displacement of blood at the activation of the thoracic pump, a phenomenon never observed in controls (Zamboni *et al*, 2007, 2009b,c). By contrast, cerebral VHs in healthy subjects are characterized by a laminar, monodirectional flow with low velocity (Valdúeza *et al*, 1996; Stolz *et al*, 1999; Baumgartner *et al*, 1997; Zamboni *et al*, 2007).

It has been established that steady laminar shear stress promotes a release of factors from endothelial

Table 1 Cerebral venous Doppler haemodynamic parameters of CCSVI

Parameters	Multiple sclerosis (%)	Neurodegenerative disease ^a (%)	Other Neuro immune disease ^b (%)	Neuro degenerative vascular disease ^c (%)	P (two-sided Fisher exact test)
1. Reflux constantly present in IJVs and/or VVs with the head at 0° and +90°	70	5 ^d	0	0	<0.0001
2. Reflux in the deep cerebral veins	50	0	0	0	<0.0001
3. High resolution B-mode evidence of proximal IJV stenoses	28	5	0	0	<0.0001
4. Flow not Doppler detectable in the IJVs and/or VVs	32	0	14	0	<0.0001
5. Negative ΔCSA in the IJV	58	32	14	32	<0.0001
Conclusive analysis ≥ 2 positive parameters	100	0	0	0	<0.0001

^aNeurodegenerative disease: Parkinson', amiotrophic lateral sclerosis, Alzheimer'.

^bNeuroimmune disease: myastenia gravis, multifocal motor neuropathy.

^cCerebrovascular disease: stroke vascular dementia.

^dThis parameter has been found only in patients with Amiotrophic lateral sclerosis and severe impairment of the muscular thoracic pump.

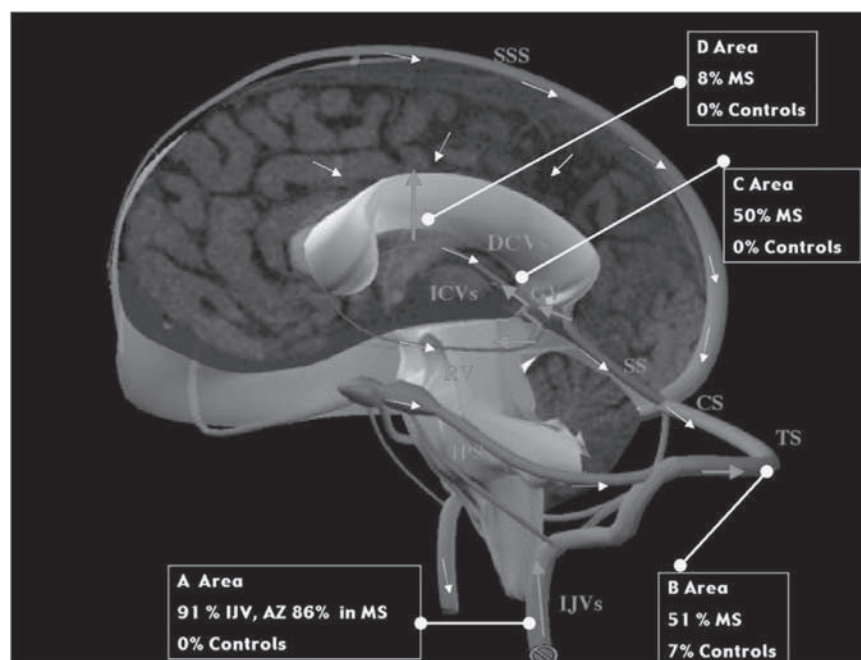

Figure 6 Reflux flow mapping in the cerebral venous system found in CCSVI-MS. Map of venous reflux flow in MS and in healthy controls. In the diagram, areas investigated by means of high resolutions vascular ultrasounds. Legends: Yellow arrows normal flow direction, red arrows reflux flow; SSS (superior sagittal sinus), CS (confluence sinus), TS (transverse sinus), SS (straight sinus), DCVs (deep cerebral veins including Galen vein (GV), internal cerebral veins (ICVs), Rosenthal vein (RV)), IPS (inferior petrosus sinus), IJVs (internal jugular veins). A Area: reflux rate in the extracranial main pathways, IJVs and azygous vein; B Area: reflux rate in the TS; C Area: reflux rate in the DCVs; D Area: reflux rate in the veins connecting the subcortical gray matter with the DCVs. The color reproduction of this figure is available on the html full text version of the manuscript.

cells that inhibit coagulation and migration of leukocytes, while simultaneously promoting normal function in endothelial cells (Bergan *et al*, 2006; Sorescu *et al*, 2004). Conversely, where there occurs a disturbance or, especially, a reversal of flow direction, one or both factors may promote an inflammatory reaction, and particularly the expression of surface adhesion molecules (Bergan *et al*, 2006; Sorescu *et al*, 2004). Therefore, the oscillatory flow

assessed in the cerebral venous system can be considered a proinflammatory stimulus, potentially contributing to MS multifactorial etiopathogenesis (Zamboni *et al*, 2007). The expression of adhesion molecules on the endothelial part of the blood/brain barrier facilitates macrophage and T-cell adhesion, migration, and infiltration, and is considered to be a crucial vascular factor in the development of MS (Frohman *et al*, 2006; Minagar *et al*, 2006; Geppert and Losy, 1999).

Table 2 Molecular and physiological parallelism in CVD and CCSVI-MS

<i>Clinical findings</i>	<i>CVD</i>	<i>References</i>	<i>CCSVI-MS</i>	<i>References</i>
Altered venous outflow hemodynamics	+++	Bergan <i>et al</i> (2006)	++	Zamboni <i>et al</i> (2007, 2009b, c)
Perivenous inflammation	+++	Bergan <i>et al</i> (2006); Zamboni <i>et al</i> (2003, 2005, 2006)	+++	Fog (1964); Adams (1988); Kermode <i>et al</i> (1990); Frohmann (2006)
Metal molecular physiology of nephron	++	Zamboni <i>et al</i> (2005)	++	Exley <i>et al</i> (2006)
NO molecular biology	++	Ailish <i>et al</i> (2008)	+	Hooper <i>et al</i> (1997)
T cell migration-infiltration	+	Wilkinson <i>et al</i> (1993)	+++	Martino <i>et al</i> (2002); Frohmann <i>et al</i> (2006); Minagar <i>et al</i> (2006)
Cytokine production (TNF- α , IFN- γ , IL-2)	+	Raffetto, (2009)	+++	Lin <i>et al</i> (1997); Frohmann (2006)
Macrophage migration-infiltration	++	Zamboni <i>et al</i> (2005); Wilkinson <i>et al</i> (1993)	+++	Adams (1988) Martino <i>et al</i> (2002); Kuenz <i>et al</i> (2005)
Iron molecular pathology	+++	Zamboni <i>et al</i> (2008)	+++	Drayer <i>et al</i> (1987)
Ferritin/hemosiderin deposits	++	Zamboni <i>et al</i> (2003, 2005)	++	Adams (1988, 1989);
MMP/TIMP molecular pathology	+++	Zamboni <i>et al</i> (2005); Herouy <i>et al</i> (2001); Wenk <i>et al</i> (2001)	+++	Fainardi <i>et al</i> (2006); Lillian <i>et al</i> (2009)
Cell adhesion molecules (CAMs) activation	+++	Wilkinson <i>et al</i> (1993)	+++	Martino <i>et al</i> (2002); Kuenz <i>et al</i> (2005)
Iron laden-macrophage	++	Zamboni (2006); Takase <i>et al</i> (2004)	++	Adams (1989); Adams <i>et al</i> (1989)
Altered pericapillary Fibrin physiology	+++	Brown (2005); Browse and Burnand (1982)	++	Adams (1989); Adams <i>et al</i> (1989); Campos-de-Magalhães <i>et al</i> (2009)
Erythrocyte extravasation	+++	Zamboni <i>et al</i> (2005); Bergan <i>et al</i> (2006)	++	Putnam (1937); Allen (1981); Adams (1989); Adams <i>et al</i> (1989)

Note: + indicates low level correlation and parallelism with few evidences available in literature search.

++ indicates moderate level correlation and parallelism with sufficient evidences available in literature search.

+++ indicates strong correlation and parallelism with major evidences available in literature search.

Molecular and Pathophysiologic Parallelism between Chronic Venous Disorder and Multiple Sclerosis: The Hypothetical Mechanism of Iron Deposition in Multiple Sclerosis

Chronic venous diseases and CCSVI associated with MS have many similarities in the molecular and physiologic mechanisms involved in iron-mediated disease development. The basic molecular mechanisms involved in iron overload and oxidative stress, leading to inflammation in CCSVI and CVD, follow similar routes at the molecular level (Simka and Rybak, 2008). In CVD, the chain is triggered by altered VHs with consequent disturbed microcirculation, bringing about erythrocyte extravasation as a primary source of iron stores (Bergan *et al*, 2006; Zamboni *et al*, 2006, 2008). We hypothesize that the same mechanism could also be responsible for iron deposition in CCSVI associated with MS (Zamboni, 2006; Zamboni *et al*, 2008). Histology confirms erythrocyte extravasation in brain plaques of MS just at the perivenular level (Adams, 1988, 1989; Zamboni, 2006). Figure 1 depicts a streak of blood

encircling the venous wall in an MS plaque. The mechanisms involved in MS and CVD have many common features that exhibit intriguing similarities in the iron-mediated pathophysiology of the disease mechanisms (Zamboni, 2006). The recent description of altered VHs, together with immune cascade infiltration, systemic cellular pool extravasations, altered physiology of nephron metallobiology and classical theories explaining fibrin cuff and T-cell iron-laden macrophages indicate many similarities between MS and CVD, and are summarized in Table 2.

In CVD, it is well established that the same altered VH conditions negatively affect tissue drainage, with development of chronic inflammation, iron deposition, and various degrees of tissue injury. In CVD at the microcirculatory level, erythrocyte sludge facilitates the transmigration of these cells and subsequent extravascular hemolysis, leading to increased pericapillary iron deposition (Bergan *et al*, 2006; Zamboni *et al*, 2005; Zamboni, 2006). Interestingly, several peculiar histologic aspects of insufficient venous drainage, that is, erythrocyte extravasation, iron-laden macrophages with extracellular hemosi-

derin deposits, and pericapillary fibrin cuffs, have also been demonstrated in CCSVI associated with MS (Adams, 1988, 1989; Zamboni *et al*, 2008).

Perspectives in advanced magnetic resonance imaging techniques

Recent advances in imaging techniques for iron detection may contribute substantially to understanding the role of iron in MS pathology and to developing iron-based biomarkers for disease progression (Ceccarelli *et al*, 2009), which might correlate better to the CCSVI condition. Recently published studies support the hypothesis that MS progresses along the venous vasculature, exactly as the reflux pathways described above (Hammond *et al*, 2008; Haacke *et al*, 2009a,b). However, at present, despite the intriguing parallel in the mechanisms of iron deposition between CCSVI and CVD, we cannot definitely prove this hypothesis. Advanced MRI techniques will be probably needed for deeper insights. Absolutely promising from this point of view is the susceptibility weighted neuroimaging technique (SWI), which uses the magnetic susceptibility differences of tissues to generate a unique contrast (Haacke *et al*, 2005), technically different from that of spin density, T1-weighted, T2-weighted, which can detect iron deposits (Tjoia *et al*, 2005; Zivadinov and Bakshi, 2004; Zivadinov *et al*, 2008). Additionally, SWI is capable of extracting and impressively depicting the morphology of cerebral veins, possibly measuring the cerebral blood volume (Haacke *et al*, 2009a,b). In perspective, the ability to unravel cerebral blood volume changes in MS and oxygen saturation changes is another key element that may be possible combining SWI with single vessel imaging (Haacke *et al*, 1997; Trapp and Stys, 2009) or susceptibility mapping (Haacke *et al*, 2005), all of which may help paint a more consistent picture of what is happening on the venous side in the course of CCSVI.

Moreover, recently researchers have shown that ultra-small superparamagnetic particles of iron oxide (USPIO) can visualize cellular infiltration and pluriformity of inflammation in MS more accurately than do traditional techniques.

On systemic application, USPIO is preferentially phagocytosed by monocytes before clearance within the reticuloendothelial system of the liver, spleen, and lymph nodes. On acute migration into the diseased nervous system, these iron oxide-laden macrophages become visible on MRI by the superparamagnetic effects of iron oxide resulting in a signal loss on T2-weighted and/or bright contrast on T1-weighted MRI. Iron oxide-contrast-enhanced MRI allowed *in vivo* visualization of cellular inflammation in patients with MS (Stoll and Bendszus, 2009). Importantly, cellular MRI provides additional information to gadolinium-DTPA-enhanced MRI as cel-

lular infiltration and breakdown of the blood-brain barrier are not closely linked (Dousset *et al*, 2006).

In addition, USPIO-enhanced MRI seems to be a new marker for diffuse inflammation in MS normal-appearing white matter (Vellinga *et al*, 2009). Interestingly, three patterns of USPIO-enhancement have been observed, contrary to routine Gd-DTPA, showing that sensitivity and specificity of MRI in MS can be improved using USPIO. These patterns are (1) focal enhancement, (2) ring-like enhancement, and (3) return to isointensity of an earlier hypointense lesion (Vellinga *et al*, 2008). Both USPIO and SWI detect ring-like enhancement in MS lesions. Perhaps these two approaches could be combined, thereby contributing to a better understanding of the anatomical and functional relationships between cerebral veins and plaques in MS.

Finally, the latest and most promising technique is 4D MRI angiography, which may make it possible to measure blood flow in cerebral veins, helping to confirm and/or correlate the transcranial Doppler hemodynamic parameters described above (Eddleman *et al*, 2009; Spuentrup *et al*, 2009; Willinek *et al*, 2008).

Acknowledgements

Hilarescere Foundation supports a research program on Venous Function and Multiple Sclerosis at the Vascular Diseases Center, University of Ferrara, Italy. AVS thanks to European School of Molecular Medicine (SEMM) for supporting his own research grant. We thank Uttara Bayani, MS, for invaluable assistance at various stages of manuscript preparation. We thank Mrs Patricia Jo Ennis for her revision of the English language.

Conflict of interest

The authors declare no conflict of interest.

References

- Abo-Krysha N, Rashed L (2008) The role of iron dysregulation in the pathogenesis of multiple sclerosis: an Egyptian study. *Mult Scler* 14:602
- Adams CW (1988) Perivascular iron deposition and other vascular damage in multiple sclerosis. *J Neurol Neurosurg Psychiatry* 51:260–5
- Adams CW (1989) Vascular aspects of multiple sclerosis. In: *A Color Atlas of Multiple Sclerosis and Other Myelin Disorders*. London: Wolfe Medical Publication, 184–7
- Adams CW, Poston RN, Buk SJ (1989) Pathology, histochemistry and immunocytochemistry of lesions in acute multiple sclerosis. *J Neurol Sci* 92:291–306
- Ailish MB, Peter D, O'Brien T, Pandit AS (2008) The use of therapeutic gene eNOS delivered via a fibrin scaffold enhances wound healing in a compromised wound model. *Biomaterials* 29:3143–51
- Allen IV (1981) The pathology of multiple sclerosis hypotheses. *Neuropathol Appl Neurobiol* 7:169

- Altamura S, Muckenthaler MU (2009) Iron toxicity in diseases of aging: Alzheimer's disease, Parkinson's disease and atherosclerosis. *J Alzheimer Dis* 16:879–95
- Barnett MH, Sutton I (2006) The pathology of multiple sclerosis: a paradigm shift. *Curr Opin Neurol* 19:242–7
- Baumgartner RW, Arnold M, Gönner F, Staikow I, Herrmann C, Rivoir A, Müri RM (1997) Contrast-enhanced transcranial color-coded duplex sonography in ischemic cerebrovascular disease. *Stroke* 28:2473–8
- Bergan JJ, Schmid-Schönbein GW, Smith PDC, Nicolaidis AN, Boisseau MR, Bo E (2006) Chronic venous disease. *N Engl J Med* 355:488–98
- Brown J (2005) The role of the fibrin cuff in the development of venous leg ulcers. *J Wound Care* 14:324–7
- Browse NL, Burnand KG (1982) The cause of venous ulceration. *Lancet* 2:243–5
- Brusko TM, Wasserfall CH, Agarwal A, Kapturczak MH, Atkinson MA (2005) An integral role for heme oxygenase-1 and carbon monoxide in maintaining peripheral tolerance by CD4+CD25+ regulatory T cells. *J Immunol* 174:5181–6
- Bush AI (2000) Metals and neuroscience. *Curr Opin Chem Biol* 4:184–91
- Campos-de-Magalhães M, José de Almeida A, Papaiz-Alvarenga RM, Gadelha T, Morais-de-Sá CA, Alves-Leon SV (2009) plasma antithrombin activity in patients with relapsing-remitting and secondary progressive multiple sclerosis. *Clin Neurol Neurosurg* 111:407–11
- Ceccarelli A, Filippi M, Neema M, Arora A, Valsasina P, Rocca M, Healy B, Bakshi R (2009) T2 hypointensity in the deep gray matter of patients with benign multiple sclerosis. *Mult Scler* 15:678–86
- Charcot J (1868) Histologie de la sclérose en plaques. *Gazette des Hôpitaux, Paris* 41:554–5
- Chari DM (2007) Remyelination in multiple sclerosis. *Int Rev Neurobiol* 79:589–620
- Chua ACG, Graham RM, Trinder D, Olynyk JK (2007) The regulation of cellular iron metabolism. *Crit Rev Clin Lab Sci* 44:413–59
- Compston A, Coles A (2002) Multiple sclerosis. *Lancet* 359:1221–31
- Dousset V, Brochet B, Deloire MS, Lagoarde L, Barroso B, Caille JM, Petry KG (2006) MR imaging of relapsing multiple sclerosis patients using ultra-small-particle iron oxide and compared with gadolinium. *Am J Neuroradiol* 27:1000–5
- Drayer B, Burger P, Hurwitz B, Dawson D, Cain J (1987) Reduced signal intensity on MR images of thalamus and putamen in multiple sclerosis: increased iron content? *Am J Roentgenol* 149:357–63
- Eddleman CS, Jeong HJ, Hurley MC, Zuehlsdorff S, Dabus G, Getch CG, Batjer HH, Bendok BR, Carroll TJ (2009) 4D radial acquisition contrast-enhanced MR angiography and intracranial arteriovenous malformations. Quickly approaching digital subtraction angiography. *Stroke* 40:2749–53
- Exley C, Mamutse G, Korchazhkina O, Eleanor P, Stanislav S, Anthony P, Hawkins C (2006) Elevated urinary excretion of aluminium and iron in multiple sclerosis. *Mult Scler* 12:533–40
- Fainardi E, Castellazzi M, Bellini T, Manfrinato MC, Baldi E, Casetta I, Paolino E, Granieri E, Dallochio F (2006) Cerebrospinal fluid and serum levels and intrathecal production of active matrix metalloproteinase-9 (MMP-9) as markers of disease activity in patients with multiple sclerosis. *Mult Scler* 12:294–301
- Fog T (1964) Vessel-plaque relationships and CSF and brain tissue changes in multiple sclerosis. *Acta Neurol Scand* 40:9–15
- Fog T (1965) The topography of plaques in multiple sclerosis with special reference to cerebral plaques. *Acta Neurol Scand Suppl* 15:1–161
- Franceschi C (2009) The unsolved puzzle of multiple sclerosis and venous function. *J Neurol Neurosurg Psychiatry* 80:358
- Frohman EM, Racke MK, Raine CS (2006) Multiple sclerosis—the plaque and its pathogenesis. *N Engl J Med* 354:942–55
- Geppert A, Losy J (1999) TNF-alpha and soluble TNF receptor p55 in patients with multiple sclerosis. *Neurol Neurochir Pol* 33:807–14
- Giaume C, Kirchhoff F, Matute C, Reichenbach A, Verkhratsky A (2007) Glia: the fulcrum of brain diseases. *Cell Death Differ* 14:1324–35
- Grant SM, Wiesinger JA, Beard JL, Cantorna MT (2003) Iron-deficient mice fail to develop autoimmune encephalomyelitis. *J Nutr* 133:2635–8
- Haacke EM, Lai S, Reichenbach JR, Kuppusamy K, Hoogenraad FGC, Takeichi H, Lin W (1997) *In vivo* measurement of blood oxygen saturation using magnetic resonance imaging: a direct validation of the blood oxygen level-dependent concept in functional brain imaging. *Hum Brain Mapp* 5:341–6
- Haacke EM, Makki M, Ge Y, Maheshwari M, Vivek S, Jiani H, Madeswaran S, Zhen W, Zahid L, Yang X, Omar K, James G, Robert IG (2009a) Characterizing iron deposition in multiple sclerosis lesions using susceptibility weighted imaging. *J Magn Reson Imaging* 29:537–44
- Haacke EM, Mittal S, Wu Z, Neelavalli J, Cheng NYC (2009b) Susceptibility-weighted imaging: technical aspects and clinical applications, part 1. *Am J Neuroradiol* 30:19–30
- Haacke EM, Cheng NYC, Michael JH, Qiang L, Jaladhar N, Robert JO, Asadullah K, Muhammad A, Wolff K, Andre O (2005) Imaging iron stores in the brain using magnetic resonance imaging. *Magn Reson Imaging* 23:1–25
- Hammond KE, Metcalf M, Carvajal L, Okuda DT, Srinivasan R, Vigneron D, Nelson SJ, Pelletier D (2008) Quantitative *in vivo* magnetic resonance imaging of multiple sclerosis at 7 Tesla with sensitivity to iron. *Ann Neurol* 64:707–13
- Herouy Y, Mellios P, Banderir E, Dichmann S, Nockowski P, Schöpf E, Norgauer J (2001) Inflammation in stasis dermatitis up regulates MMP-1, MMP-2 and MMP-13 expression. *J Dermat Sci* 25:198–205
- Hirose W, Ikematsu K, Tsuda R (2003) Age-associated increase in heme oxygenase-1 and ferritin immunoreactivity in the autopsied brain. *Leg Med* 5(Suppl. 1):360–6
- Hooper DC, Bagasra O, Marini JC, Anna Z, Tsuyoshi S, Ohnishi RK, Jean MC, Ashit BS, Lisa B, John LF, Takaaki A, Hiroshi M, Hillary K (1997) Prevention of experimental allergic encephalomyelitis by targeting nitric oxide and peroxynitrite: implications for the treatment of multiple sclerosis. *Proc Natl Acad Sci USA* 94:2528–33
- Hunt I (2009) Chapter 18: Enols and Enolates—The Michael Additions. University of Calgary. Available at: http://en.wikipedia.org/wiki/Michael_addition#cite_note-0. Accessed March 16
- Jeong SY, Rathore KI, Schultz K, Ponka P, Arosio P, David S (2009) Dysregulation of iron homeostasis in the CNS contributes to disease progression in a mouse model of amyotrophic lateral sclerosis. *J Neurosci* 29:610–9

- Ke Y, Qian ZM (2003) Iron misregulation in the brain: a primary cause of neurodegenerative disorders. *Lancet Neurol* 2:246–53
- Kermode AG, Thompson AJ, Tofts PD, Macmanus G, Kendall BE, Kingsley DPE, Mosley IF, Rudge P, McDonald WI (1990) Breakdown of the blood brain barrier precedes symptoms and other MRI signs of new lesions in multiple sclerosis: pathogenetic and clinical implications. *Brain* 113:1477–89
- Kidd D, Barkhof F, McConnell R, Algra PR, Allen IV, Revesz T (1999) Cortical lesions in multiple sclerosis. *Brain* 122:17–26
- Koeppen AH (1995) The history of iron in the brain. *J Neurol Sci* 134(Suppl.):1–9
- Kuenz B, Lutterotti A, Khalil M, Ehling R, Gneiss C, Deisenhammer F, Reindl M, Berger T (2005) Plasma levels of soluble adhesion molecules sPECAM-1, sP-selectin and sE-selectin are associated with relapsing-remitting disease course of multiple sclerosis. *J Neuroimmunol* 167:143–9
- Law M, Saindane AM, Ge Y, James SB, Glyn J, Lois JM, Joseph H, Robert IG (2004) Microvascular abnormality in relapsing-remitting multiple sclerosis: perfusion MR imaging findings in normal-appearing white matter. *Radiology* 231:645–52
- Lee BB, Villavicencio L, Kim YW, Do YS, Koh KC, Lim HK, Lim JH, Ahn KW (2006) Primary Budd-Chiari syndrome: outcome of endovascular management for suprahepatic venous obstruction. *J Vasc Surg* 43:101–8
- Levenson CW, Tassabehji NW (2004) Iron and ageing: an introduction to iron regulatory mechanisms. *Ageing Res Rev* 3:251–63
- LeVine SM, Chakrabarty A (2004) The role of iron in the pathogenesis of experimental allergic encephalomyelitis and multiple sclerosis. *Ann N Y Acad Sci* 1012: 252–66
- Lillian AB, Ramsey S, Esther G, Carole LW, Liljana KB, Damir J, Douglas WE (2009) Matrix metalloproteinase-7 facilitates immune access to the CNS in experimental autoimmune encephalomyelitis. *BMC Neurosci* 10:17
- Lin J, Li L, Gao Y, Min B, Xu X (1997) IL-2, IFN-gamma, and TNF-alpha mRNA expression in peripheral blood mononuclear cells in patients with multiple sclerosis. *Zhongguo Yi Xue Ke Xue Yuan Xue Bao* 19:24–8
- Martino G, Adorini L, Rieckmann P, Hillert J, Kallmann B, Comi G, Filippi M (2002) Inflammation in multiple sclerosis: the good, the bad, and the complex. *Lancet Neurol* 1:499–509
- Menegatti E, Zamboni P (2008) Doppler haemodynamics of cerebral venous return. *Curr Neurovasc Res* 5:260–5
- Minagar A, Jy W, Jimenez JJ, Alexander JS (2006) Multiple sclerosis as a vascular disease. *Neurol Res* 28:230–5
- Noseworthy JH, Lucinetti C, Rodriguez M, Weinshenker BG (2000) Multiple sclerosis. *N Engl J Med* 343:938–52
- Porto G, De Sousa M, Subramaniam N (2007) Iron overload and immunity. *World J Gastroenterol* 13:4707–15
- Putnam TJ (1937) Lesions of 'encephalomyelitis' and multiple sclerosis. Venous thrombosis as the primary alteration. *JAMA* 108:1477
- Raffetto JD (2009) Dermal pathology, cellular biology, and inflammation in chronic venous disease. *Thromb Res* 123(Suppl. 4): S66–71
- Raju S, Hollis K, Neglen P (2006) Obstructive lesions of the inferior vena cava: clinical features and endovenous treatment. *J Vasc Surg* 44:820
- Regis G, Bosticardo M, Conti L, De Angelis S, Boselli D, Tomaino B, Bernabei P, Giovarelli M, Novelli F (2005) Iron regulates T-lymphocyte sensitivity to the INF-gamma/STAT1 signaling pathway *in vitro* and *in vivo*. *Blood* 105:3214–21
- Rouault TA (2001) Iron in the brain. *Nat Genet* 28:299–300
- Sayre LM, Moreira PI, Smith MA, Perry G (2005) Metal ions and oxidative protein modification in neurological disease. *Ann Ist Super Sanita* 41:143–64
- Schaller B (2004) Physiology of cerebral venous blood flow: from experimental data in animals to normal function in humans. *Brain Res Rev* 46:243–60
- Sfagos C, Makis AC, Chaidos A, Hatzimichael EC, Dalamaga A, Kosma K, Bourantas KL (2005) Serum ferritin, transferrin and soluble transferrin receptor levels in multiple sclerosis patients. *Mult Scler* 11:272–5
- Simka M, Rybak Z (2008) Hypothetical molecular mechanisms by which local iron overload facilitates the development of venous leg ulcers and multiple sclerosis lesions. *Med Hypotheses* 71:293–7
- Sipe JC, Lee P, Beutler E (2002) Brain iron metabolism and neurodegenerative disorders. *Dev Neurosci* 24: 188–96
- Sorescu GP, Song H, Tressel SL, Hwang J, Dikalov S, Smith DA, Boyd NL, Platt MO, Lassègue B, Griendling KK, Jo H (2004) Bone morphogenic protein 4 produced in endothelial cells by oscillatory shear stress induces monocyte adhesion by stimulating reactive oxygen species production from a nox1-based NADPH oxidase. *Circ Res* 95:773–9
- Spuentrup E, Wiethoff AJ, Parsons EC, Spangenberg P, Stracke CP (2009) High spatial resolution magnetic resonance imaging of experimental cerebral venous thrombosis with a blood pool contrast agent. *Eur J Radiol*; [E-pub ahead of print]
- Stankiewicz J, Panter SS, Neema M, Arora A, Batt EC, Bakshi R (2007) Iron in chronic brain disorders: imaging and neurotherapeutic implications. *Neurotherapeutics: J Am Soc Exp Neurother* 34:371–86
- Stankiewicz JM, Brass SD (2009) Role of iron in neurotoxicity: a cause for concern in the elderly? *Curr Opin Clin Nutr Metab Care* 12:22–9
- Stoll G, Bendszus M (2009) Imaging of inflammation in the peripheral and central nervous system by magnetic resonance imaging. *Neuroscience* 158:1151–60
- Stolz E, Gerriets T, Fiss I, Babacan SS, Seidel G, Kaps M (1999) Comparison of transcranial color-coded duplex sonography and cranial CT measurements for determining third ventricle midline shift in space-occupying stroke. *Am J Neuroradiol* 20:1567–71
- Sullivan JL (2004) Is stored iron safe? *J Lab Clin Med* 144:280–4
- Tan IL, van Schijndel RA, Pouwels PJ (2000) MR venography of multiple sclerosis. *Am J Neuroradiol* 21:1039–42
- Tjoia CW, Benedict RH, Weinstock-Guttman B, Fabiano AJ, Bakshi R (2005) MRI T2 hypointensity of the dentate nucleus is related to ambulatory impairment in multiple sclerosis. *J Neurol Sci* 234:17–24
- Todrich B, Pasquini JM, Garcia CI, Paez PM, Connor JR (2009) Oligodendrocytes and myelination: the role of iron. *GLIA* 57:467–78
- Trapp BD, Stys PK (2009) Virtual hypoxia and chronic necrosis of demyelinated axons in multiple sclerosis. *Lancet Neurol* 8:280–91
- Ursino M, Lodi CA (1997) A simple mathematical model of the interaction between intracranial pressure and cerebral hemodynamics. *J Appl Physiol* 82:1256–69

- Valdúeiza JM, Schmierer K, Mehraein S, Einhaupl KM (1996) Assessment of normal flow velocity in basal cerebral veins. A transcranial doppler ultrasound study. *Stroke* 27:1221–5
- Van Rensburg SJ, Johann VZ, Dinie H, Willie D, Jacobus H, Felix P, Rajiv E (2004) Biochemical model for inflammation of the brain: the effect of iron and transferrin on monocytes and lipid peroxidation. *Metab Brain Dis* 19:97–112
- Vellinga MM, Oude Engberink RD, Seewann A, Pouwels PJ, Wattjes MP, van der Pol SM, Pering C, Polman CH, de Vries HE, Geurts JJ, Barkhof F (2008) Pluriformity of inflammation in multiple sclerosis shown by ultra-small iron oxide particle enhancement. *Brain* 131:800–7
- Vellinga MM, Vrenken H, Hulst HE, Polman CH, Uitdehaag BM, Pouwels PJ, Barkhof F, Geurts JJ (2009) Use of ultrasmall superparamagnetic particles of iron oxide (USPIO)-enhanced MRI to demonstrate diffuse inflammation in the normal-appearing white matter (NAWM) of multiple sclerosis (MS) patients: an exploratory study. *J Magn Reson Imaging* 29:774–9
- Wenk J, Foitzik A, Achterberg V, Andrea S, Joachim D, Christian M, Andrea R, Peter B, Meinhard W, Wolfgang MI, Karin SK (2001) Selective pick-up of increased iron by deferoxamine-coupled cellulose abrogates the iron-driven induction of matrix degrading metalloproteinase 1 and lipid peroxidation in human dermal fibroblasts *in vitro*: a new dressing concept. *J Invest Dermatol* 116:833–9
- Wilkinson LS, Bunker C, Edwards JC, Scurr JH, Smith PD (1993) Leukocytes: their role in the etiopathogenesis of skin damage in venous disease. *J Vasc Surg* 17:669–75
- Willinek WA, Hadizadeh DR, von Falkenhausen M, Urbach H, Hoogeveen R, Schild HH, Gieseke J (2008) 4D time-resolved MR angiography with keyhole (4D-TRAK): more than 60 times accelerated MRA using a combination of CENTRA, keyhole, and SENSE at 3.0T. *J Magn Reson Imaging* 27:1455–60
- Yang F, Lum JB, McGill JR, Moore CM, Naylor SL, van Bragt PH, Baldwin WD, Bowman BH (1984) Human transferrin: cDNA characterization and chromosomal localization. *PNAS* 81:2752–6
- Zaleska MM, Floyd RA (1985) Regional lipid peroxidation in rat brain *in vitro*: possible role of endogenous iron. *Neurochem Res* 10:397–410
- Zamboni P (2006) Iron-dependent inflammation in venous disease and proposed parallels in multiple sclerosis. *J R Soc Med* 99:589–93
- Zamboni P, Consorti G, Galeotti R, Giancesini S, Menegatti E, Tacconi G, Carinci F (2009a) Venous collateral circulation of the extracranial cerebrospinal outflow routes. *Curr Neurovasc Res* 6:204–12
- Zamboni P, Galeotti R, Menegatti E, Malagoni AM, Tacconi G, Dall'Ara S, Bartolomei I, Salvi F (2009b) Chronic cerebrospinal venous insufficiency in patients with multiple sclerosis. *J Neurol Neurosurg Psychiatry* 80:392–9
- Zamboni P, Izzo M, Fogato L, Carandina S, Lanzara V (2003) Urine haemosiderin: a novel marker to assess the severity of chronic venous disease. *J Vasc Surg* 37:132–6
- Zamboni P, Izzo M, Tognazzo S, Carandina S, De Palma M, Catozzi L, Caggiati A, Scapoli G, Gemmati D (2006) The overlapping of local iron overload and HFE mutation in venous leg ulcer pathogenesis. *Free Radic Biol Med* 40:1869–73
- Zamboni P, Lanzara S, Mascoli F, Caggiati A, Liboni A (2008) Inflammation in venous disease. *Int Angiol* 27:361–9
- Zamboni P, Menegatti E, Bartolomei I, Galeotti R, Malagoni AM, Tacconi G, Salvi F (2007) Intracranial venous haemodynamics in multiple sclerosis. *Curr Neurovasc Res* 4:252–8
- Zamboni P, Menegatti E, Galeotti R, Malagoni AM, Tacconi G, Dall'ara S, Bartolomei I, Salvi F (2009c) The value of cerebral Doppler venous haemodynamics in the assessment of multiple sclerosis. *J Neurol Sci* 282:21–7
- Zamboni P, Scapoli G, Lanzara V, Izzo M, Fortini P, Legnaro A, Palazzo A, Tognazzo S, Gemmati D (2005) Serum iron and MMP-9 variations in limbs affected by chronic venous disease and venous leg ulcers. *Dermatol Surg* 31:644–9
- Zecca L, Youdim MBH, Riederer P, Connor JR, Crichton RR (2004) Iron, brain, ageing and neurodegenerative disorders. *Nat Rev Neurosci* 5:863–73
- Zivadinov R, Bakshi R (2004) Role of MRI in multiple sclerosis. I. Brain and spinal cord atrophy. *Front Biosci* 9:647–64
- Zivadinov R, Banas AC, Yella V, Abdelrahman N, Weinstock-Guttman B, Dwyer MG (2008) Comparison of three different methods for measurement of cervical cord atrophy in multiple sclerosis. *Am J Neuroradiol* 29:319–25